



PATIENT PRESENTING CLINICAL SIGNS

Snickerz Morel History: Acute onset urinary incontinence, otherwise well. No hematuria.

SPECIES Physical Examination: N/A.

Canine Urinalysis: N/A.

CBC: N/A.

BREED Serum Biochemistry: N/A.

Maltipoo Mix Radiographic Findings: N/A.

SEX

Male

AGE

9 years

ULTRASONOGRAPHIC EXAMINATION OF THE ABDOMEN

Urinary System

Small urinary bladder with a normal thickness and appearance of the wall. Normal anechoic urine with no sediment or uroliths evident.

WEIGHT

16.6 #

Normal trigone area, proximal urethra, and iliac blood vessels.

Normal iliac lymph nodes. Ureters not visualized.

INTERPRETED BY

Remo Lobetti, BVSc,
MMedVet (Med), PhD, Dipl.
ECVIM

Normal renal size with increased echogenic appearance, some loss of cortico-medullary differentiation, and normal pelvis and capsule.

Reproductive System

Prostamegaly (3 x 3.7 cm) with a diffuse hyperechogenic appearance and regular capsule. Normal appearance of the peri-prostatic tissue.

IMAGING PERFORMED BY

Dr Paul Kim

Adrenal Glands

Normal shape, echogenic appearance, position, and size. Left 1.51 x 0.56 cm, right 1.33 x 0.38 cm.

HOSPITAL NAME

Ridgefield Park Animal
Hospital

Spleen

Normal size and echogenic appearance. Smooth homogenous parenchyma, regular curvilinear capsule, and normal vasculature. No evidence of inflammatory, neoplastic, infarction, or infiltrative changes noted.

REFERRING VET

Dr Paul Kim

Liver

INVOICE

303187

Normal size, echogenic appearance, portal markings, and regular curvilinear capsule. No nodules or masses evident. Small gall bladder containing normal anechoic bile. Normal thickness and appearance of the gall bladder wall. Normal bile duct.

DATE

8/11/22

Gastrointestinal

Normal appearance of the stomach, duodenum, small intestine, ileo-cecal junction, and colon with no loss of layering, normal wall thickness and peristaltic activity, and no distension of the lumen.



PATIENT *Pancreas*

Snickerz Morel Normal size (right 0.5 cm) and echogenic appearance. Regular capsule. Normal echogenic appearance of the mesentery and fat surrounding the pancreas.

SPECIES *Free Abdomen*

Canine No mesenteric lymphadenomegaly.
No ascites.

BREED

Maltipoo Mix

ULTRASONOGRAPHIC FINDINGS

Primary Findings:

- Benign prostatic hyperplasia.

SEX

Male

Secondary Findings:

- Age-related renal changes.

AGE

9 years

WEIGHT

16.6 #

INTERPRETATION OF THE FINDINGS & FURTHER RECOMMENDATIONS

The appearance of the prostate is typical for benign prostatic hyperplasia with prostatitis an unlikely differential diagnosis.

INTERPRETED BY

Further assessment would be urinalysis.

Remo Lobetti, BVSc,
MMedVet (Med), PhD, Dipl.
ECVIM

Management would be surgical castration or chemical castration using anti-testosterone therapy.

IMAGING PERFORMED BY

Dr Paul Kim

HOSPITAL NAME

Ridgefield Park Animal
Hospital

REFERRING VET

Dr Paul Kim

INVOICE

303187

DATE

8/11/22



PATIENT IMAGES

Snickerz Morel **Pancreas**

SPECIES

Canine

BREED

Maltipoo Mix

SEX

Male

AGE

9 years

WEIGHT

16.6 #

INTERPRETED BY

Remo Lobetti, BVSc,
MMedVet (Med), PhD, Dipl.
ECVIM

IMAGING PERFORMED BY

Dr Paul Kim

HOSPITAL NAME

Ridgefield Park Animal
Hospital

REFERRING VET

Dr Paul Kim

INVOICE

303187

DATE

8/11/22



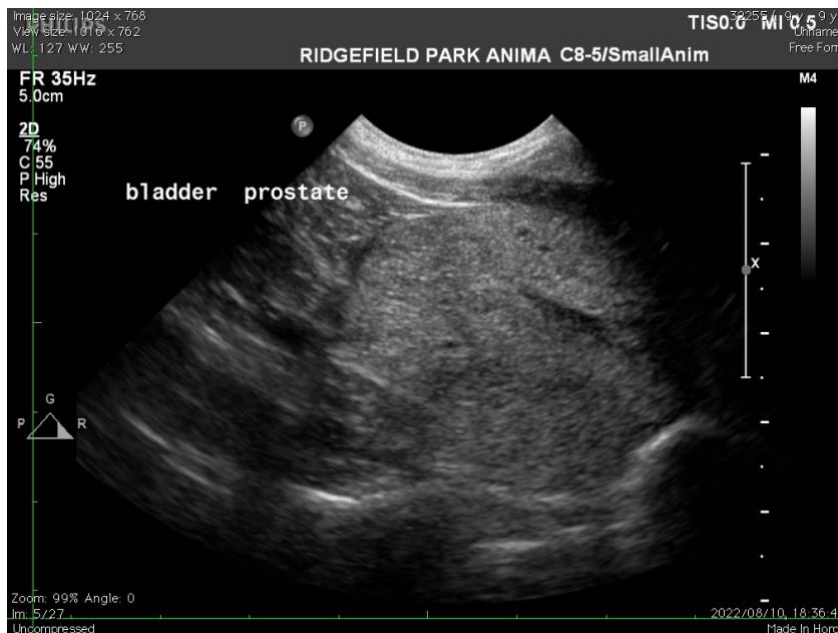

The information and recommendations provided are based on the images presented by the referring veterinarian. No evaluation can be communicated regarding pathology that was not visible in the image/video clips provided.

Thank you for this referral. If the clinical or image interpretation does not parallel your findings or if I can be of any further assistance, please contact me.

Remo Lobetti, BVSc, MMedVet (Med), PhD, Dipl. ECVIM (Internal Medicine)
rlobetti@mweb.co.za